HUMAN PHYSIOLOGY



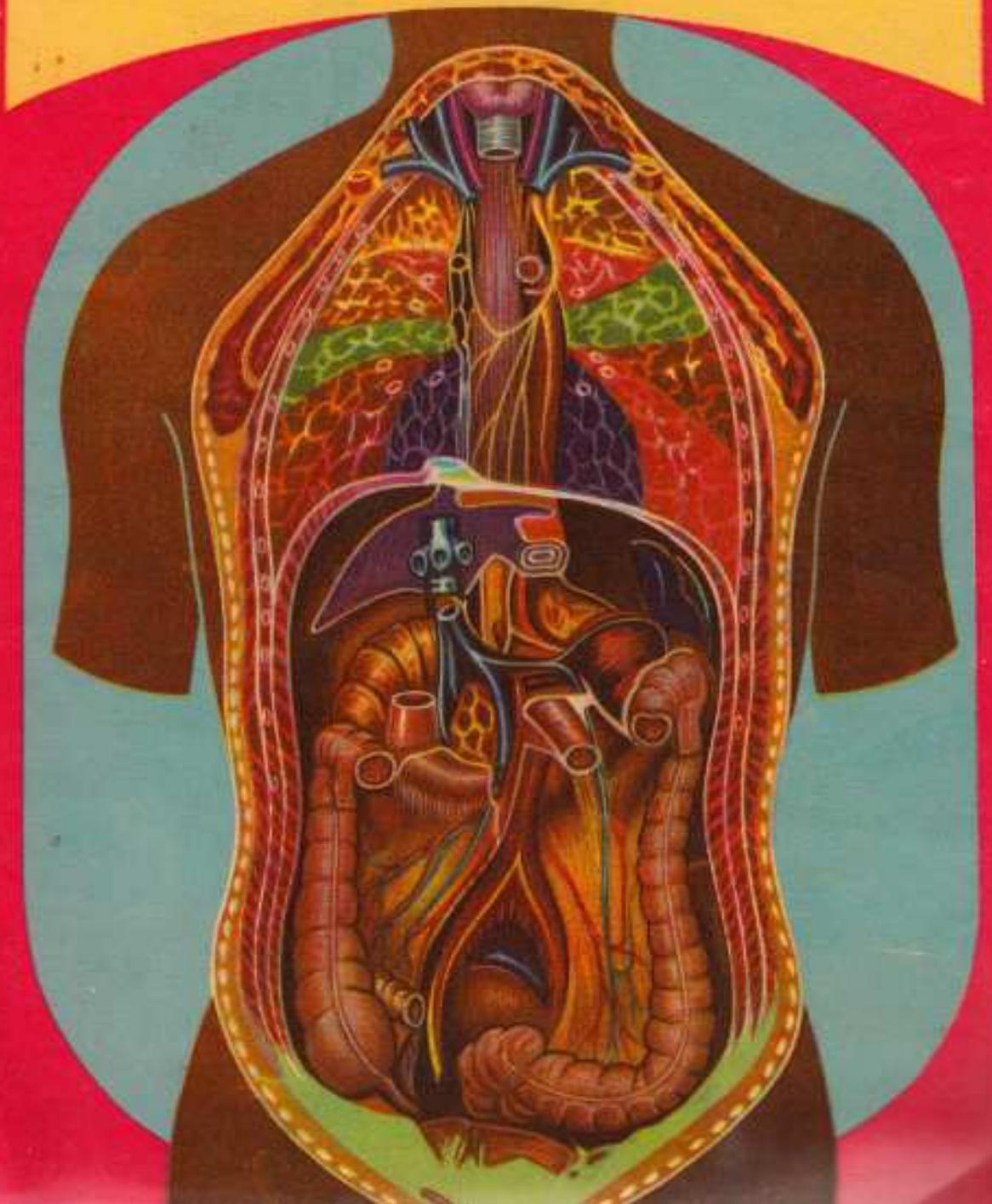

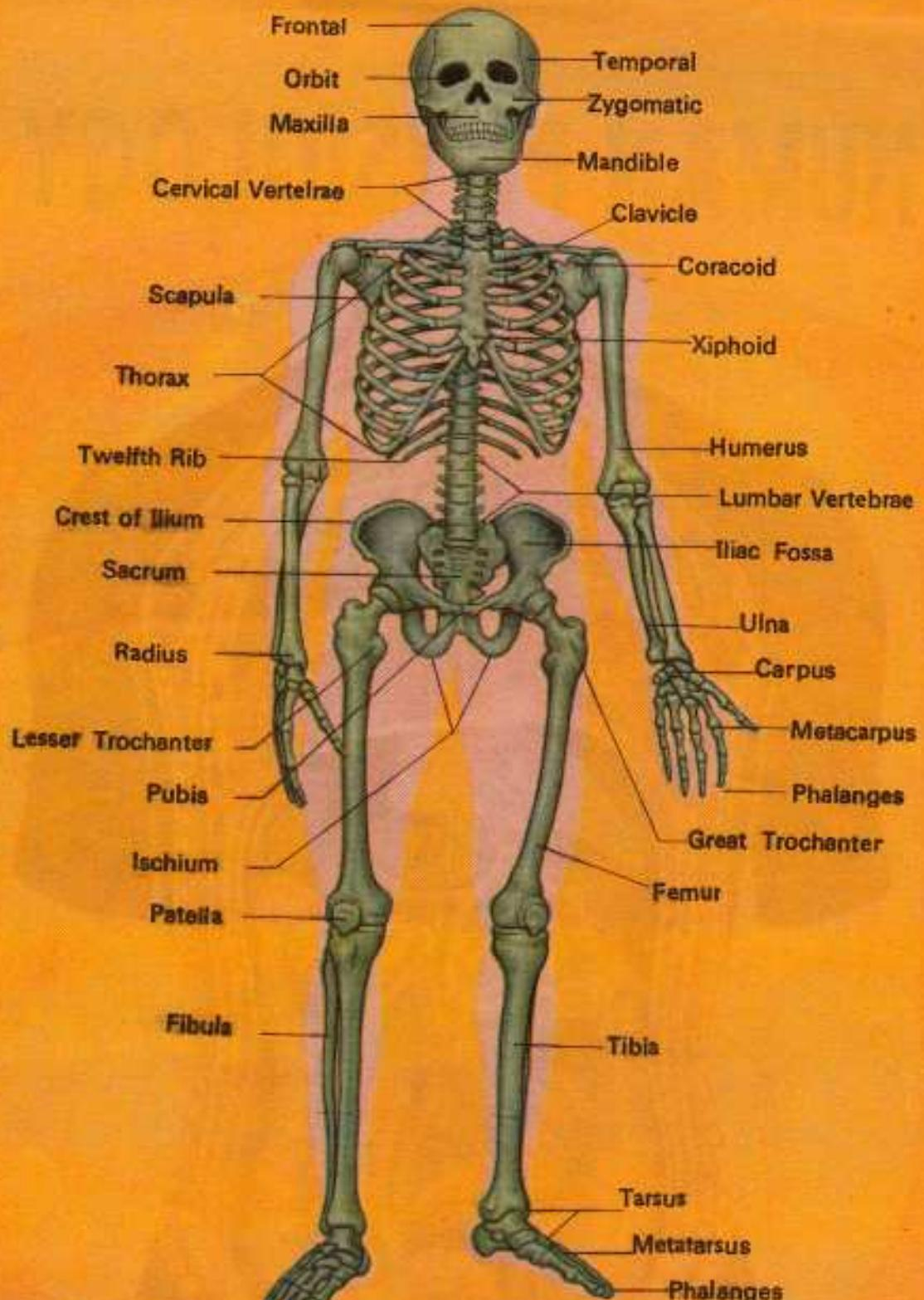

SKELETON

CRANIAL BONES

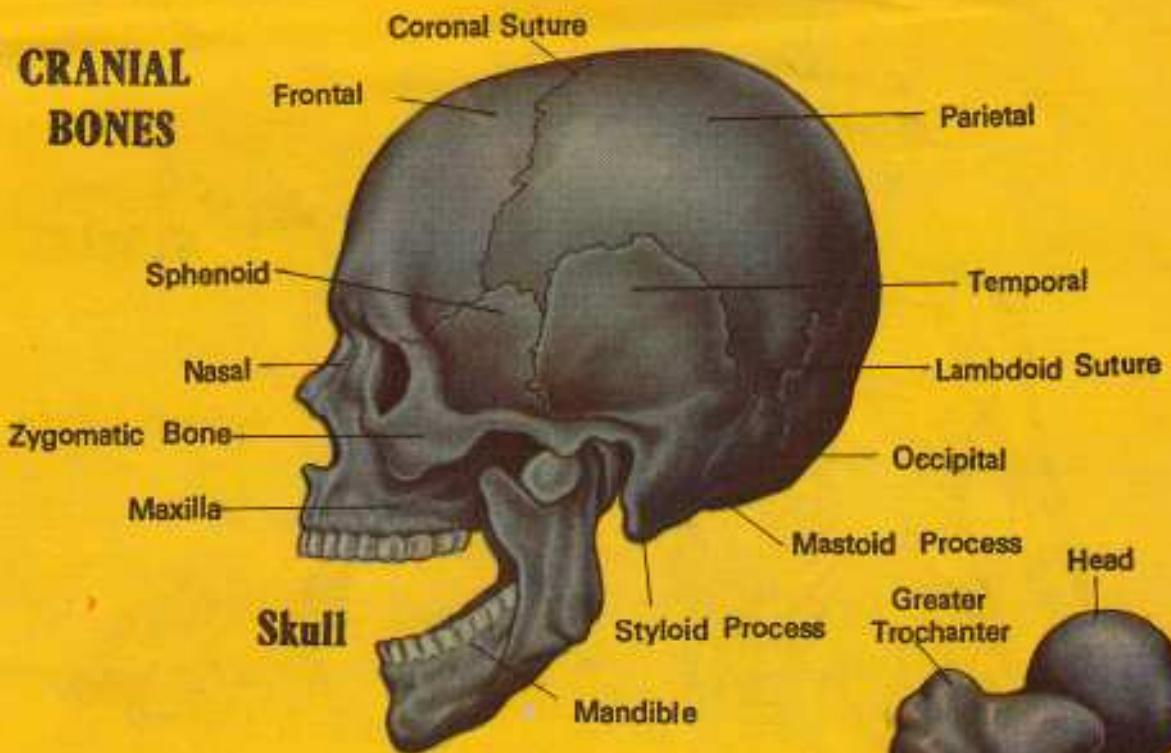

Pelvis

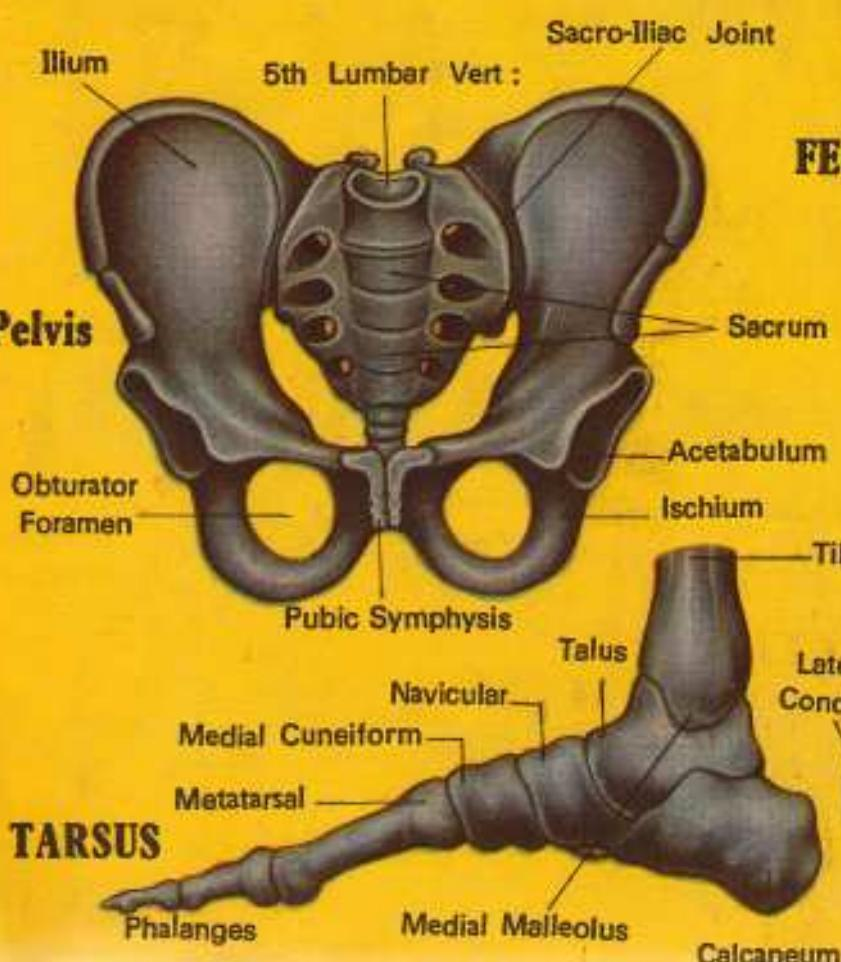

FEMUR



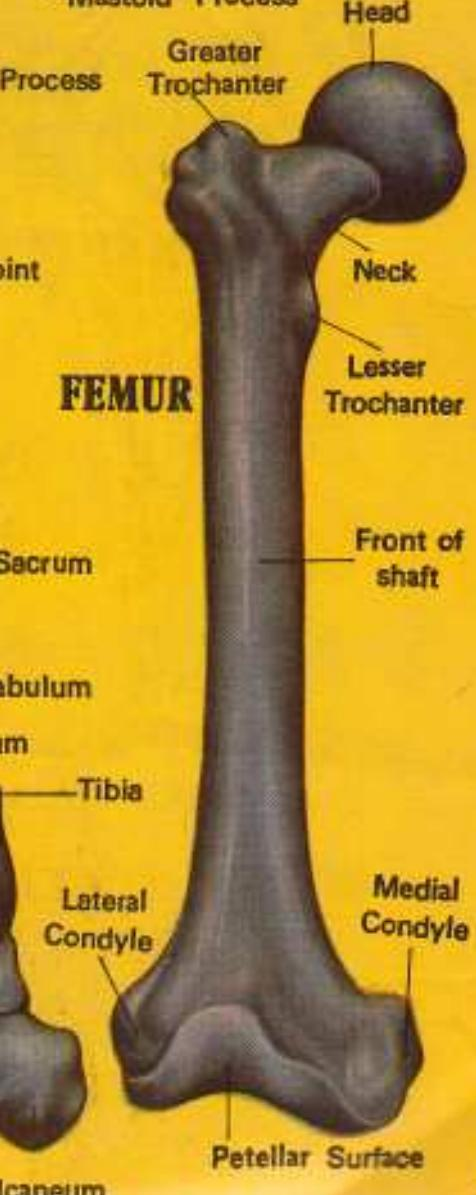

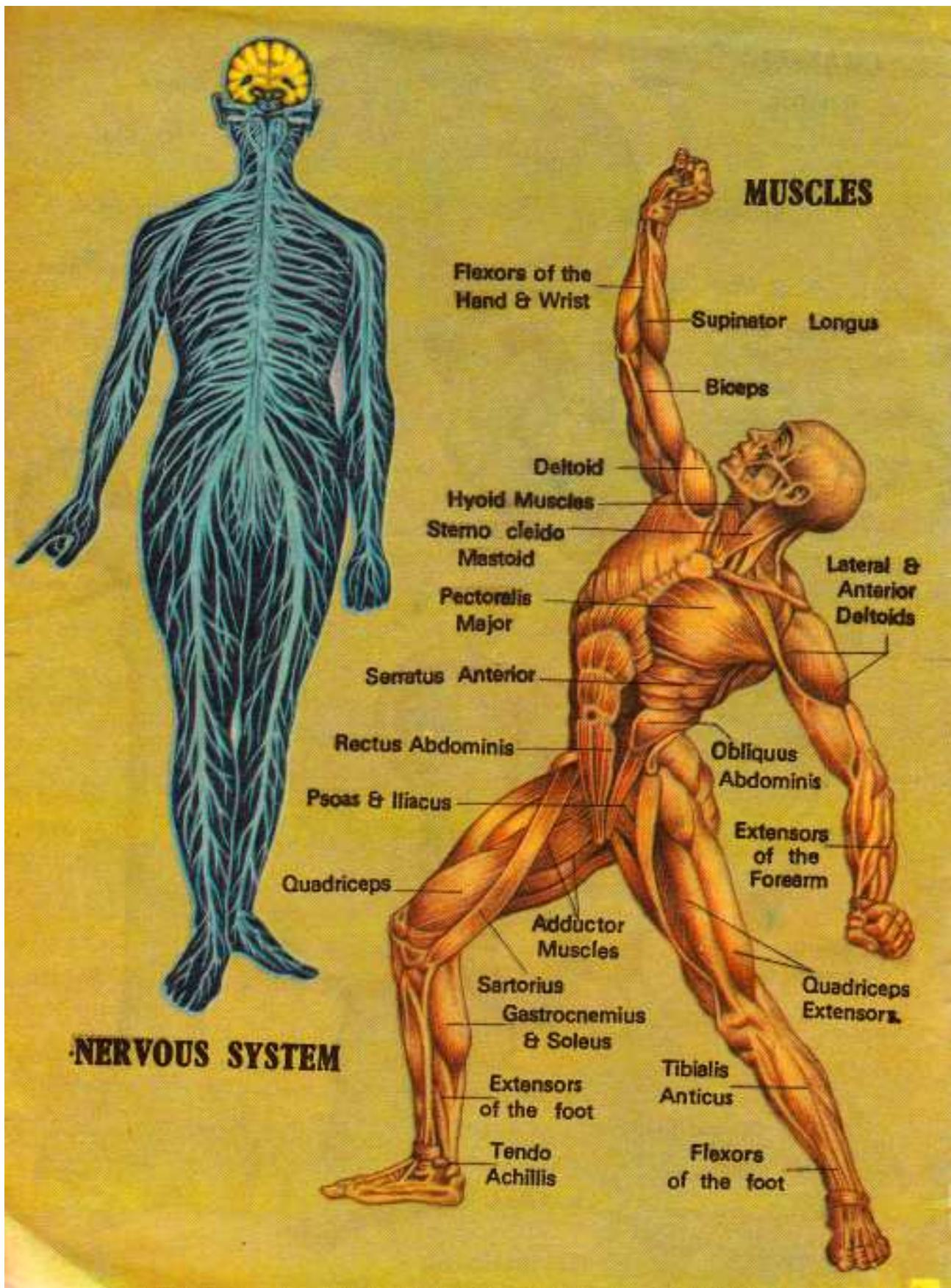

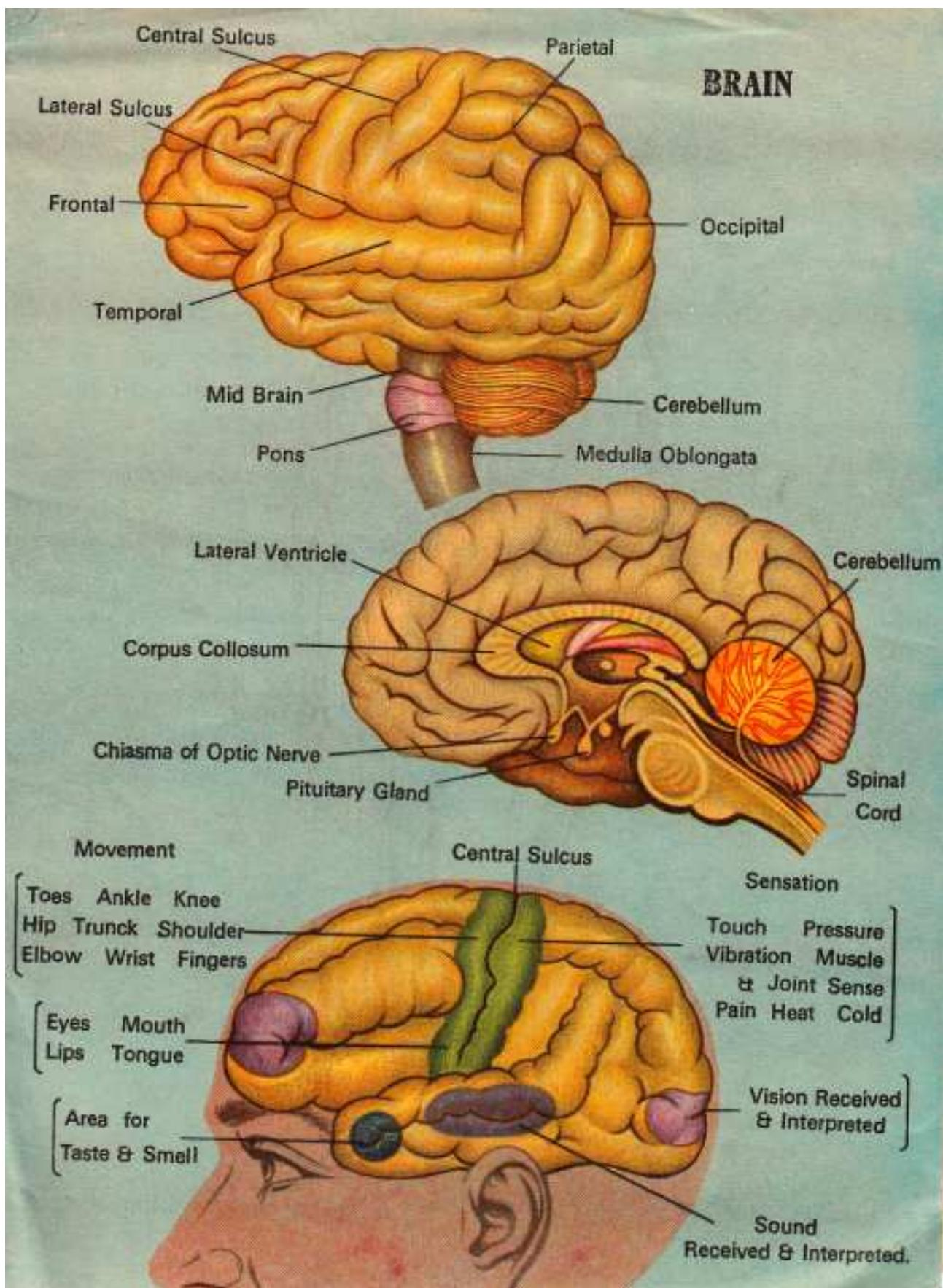

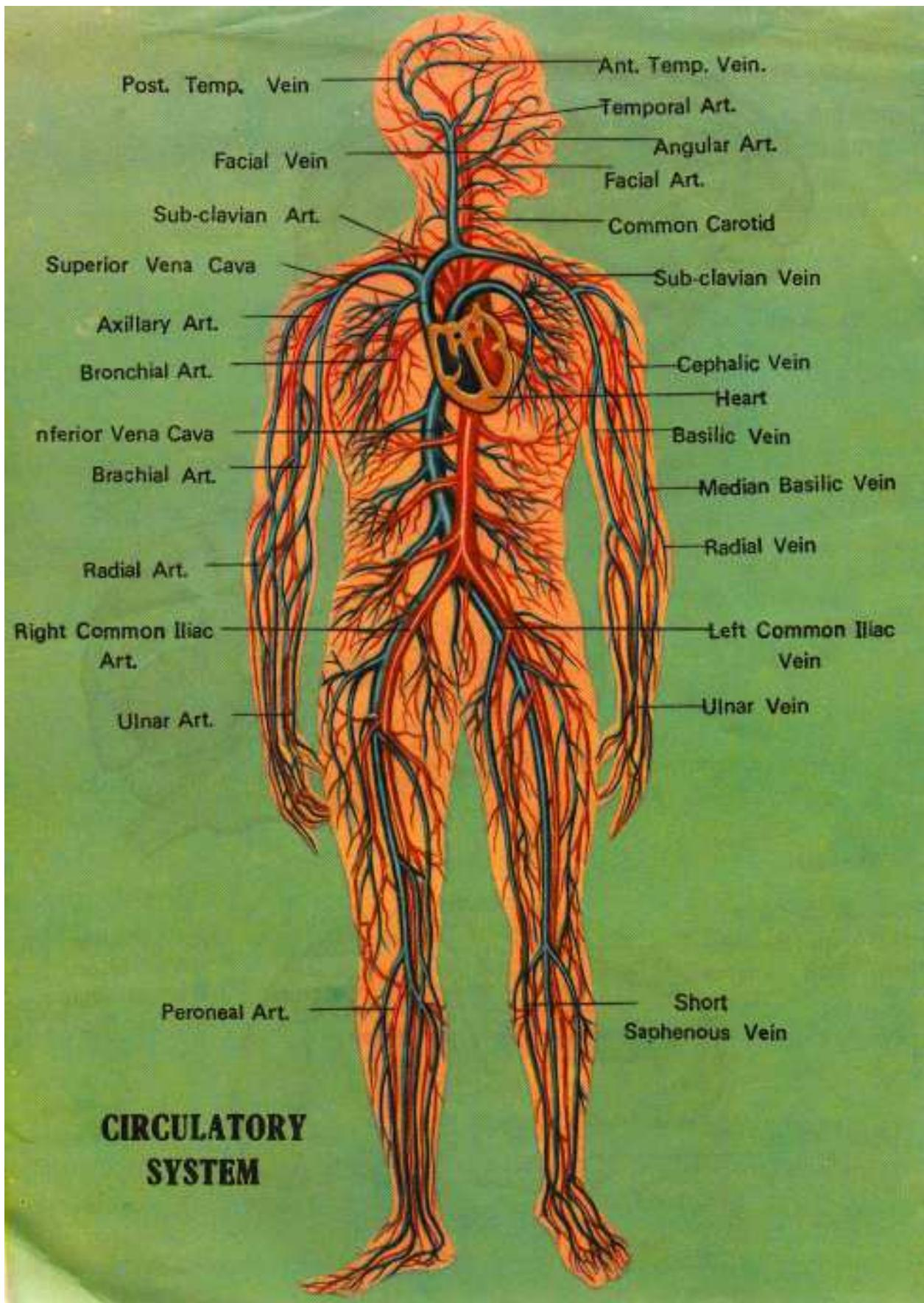

HEART

- 1 Superior Vena Cava
- 2 Rt : Atrium
- 3 Valve of Inferior Vena Cava
- 4 Rt : Coronary Artery
- 5 Tricuspid Valve
- 6 Chordae Tendineae
- 7 Wall of Rt : Ventricle
- 8 Papillary Muscle
- 9 Ventricular Septum



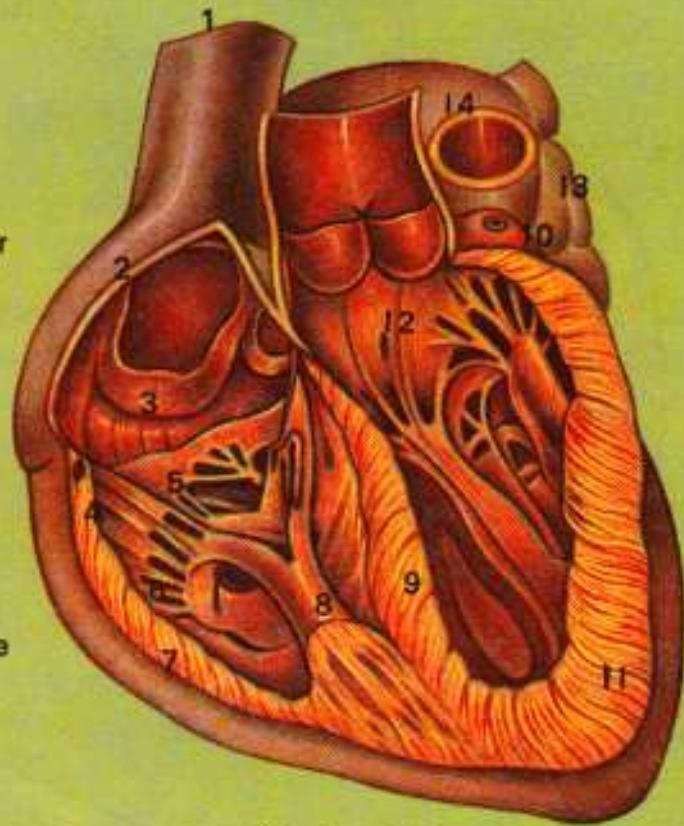

(Interior of Heart)

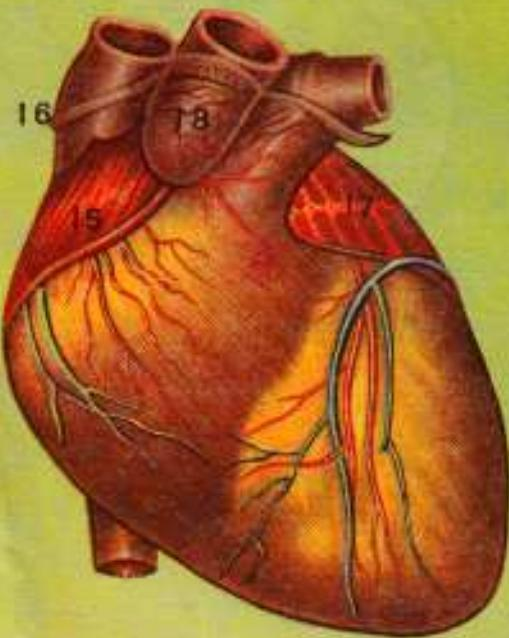

(Seen from front)

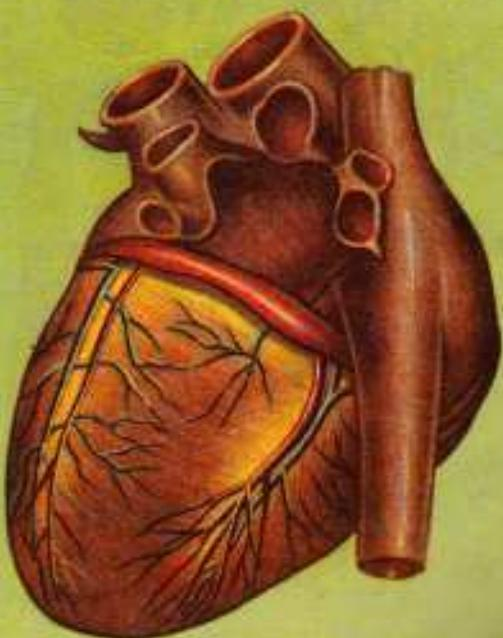

(Seen from rear)

- 10 Lt : Coronary Artery
- 11 Wall of Lt : Ventricle
- 12 Mitral Valve
- 13 Lt : Atrium
- 14 Pulmonary trunk (cut)
- 15 Rt : Auricle
- 16 Pericardium
- 17 Lt : Auricle
- 18 Aorta



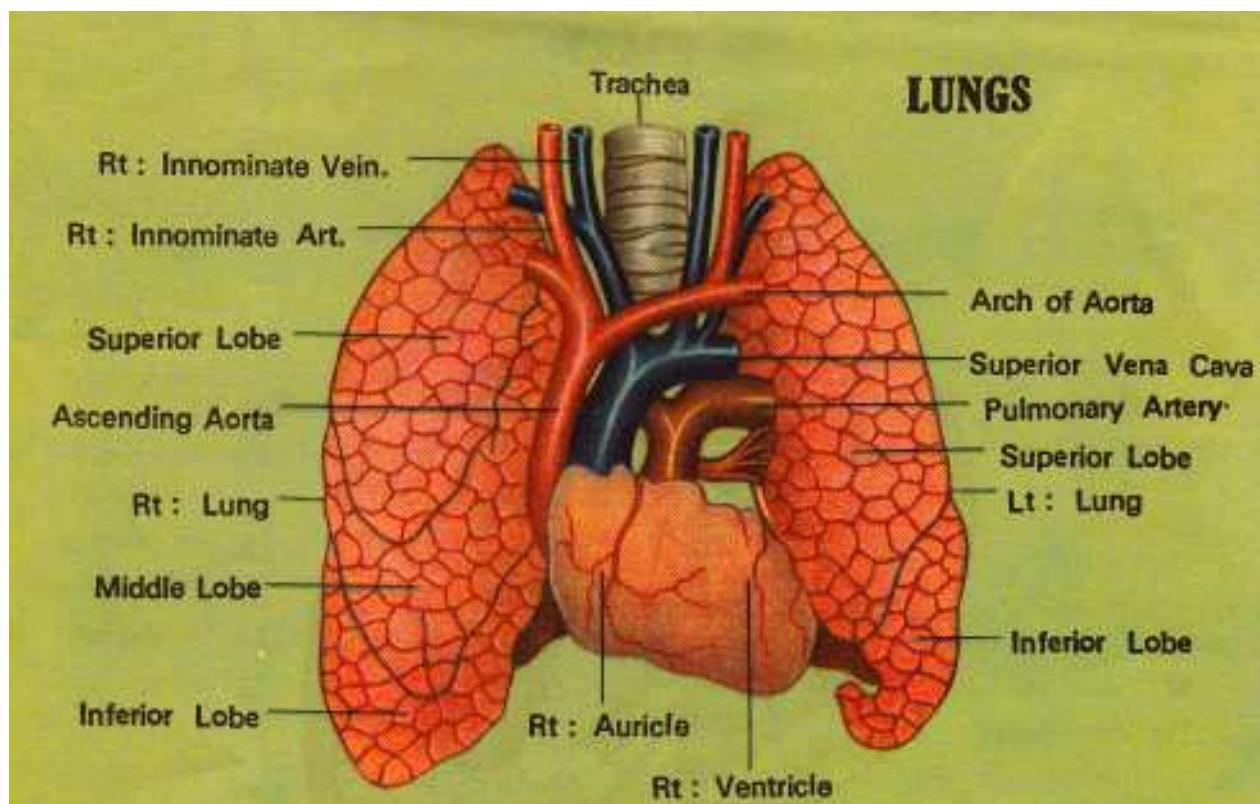

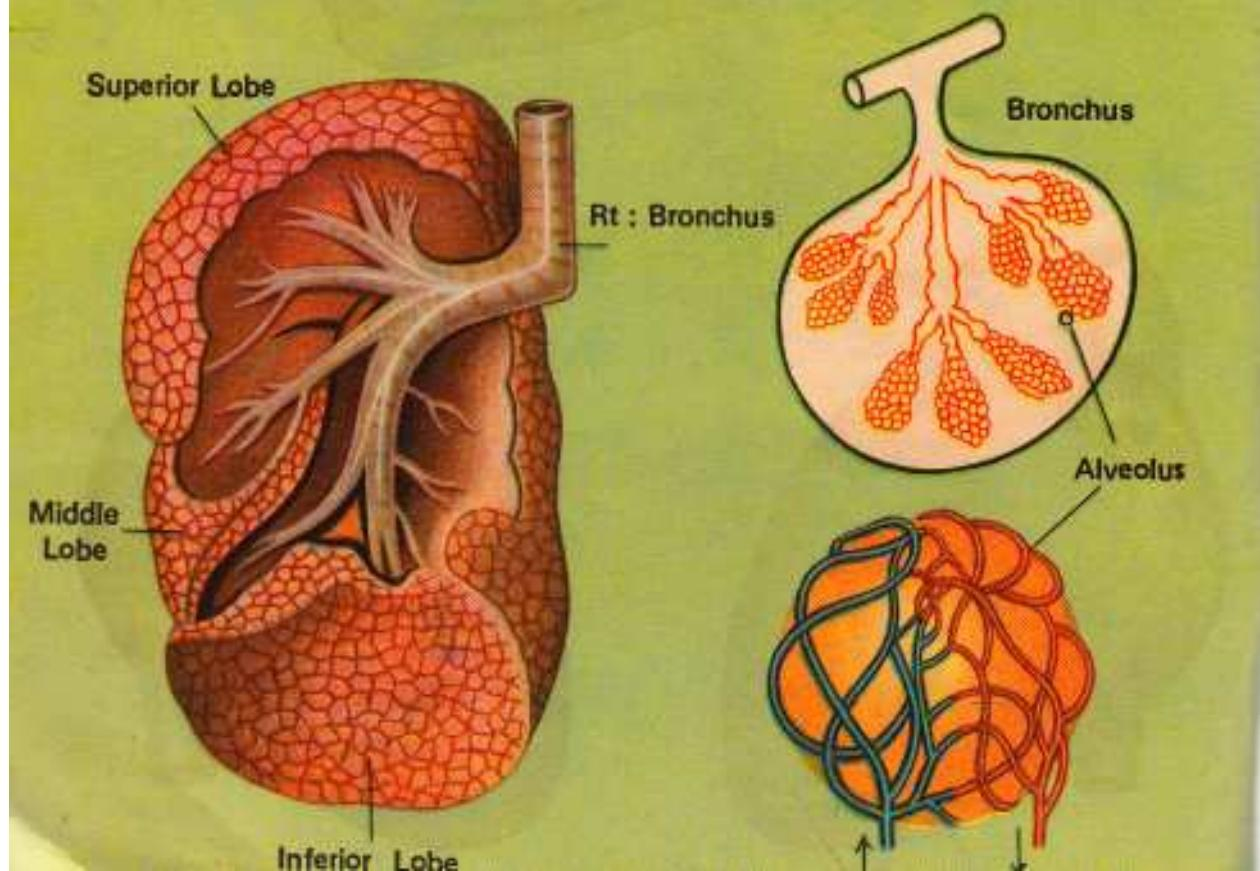

DIGESTIVE SYSTEM





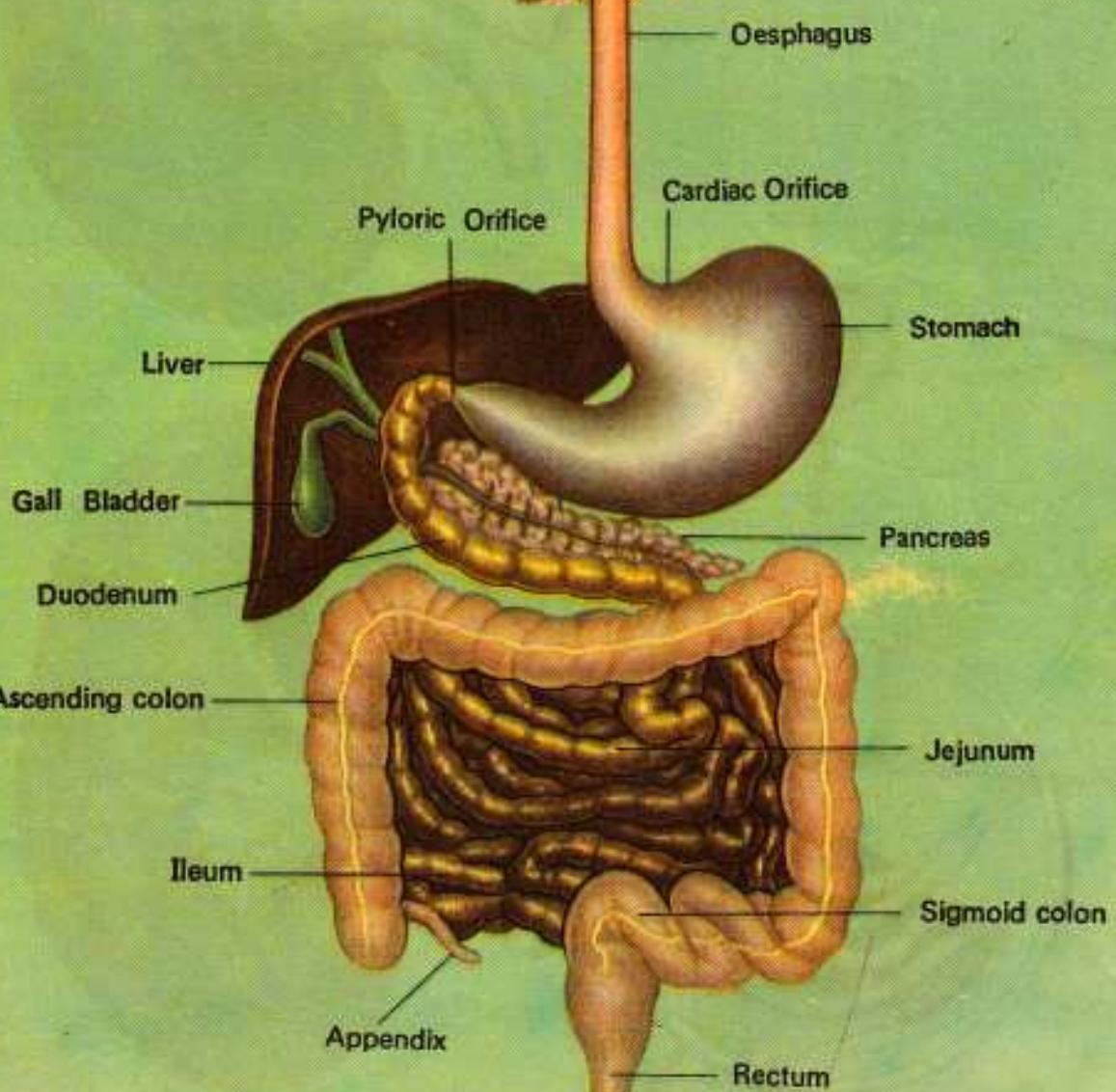

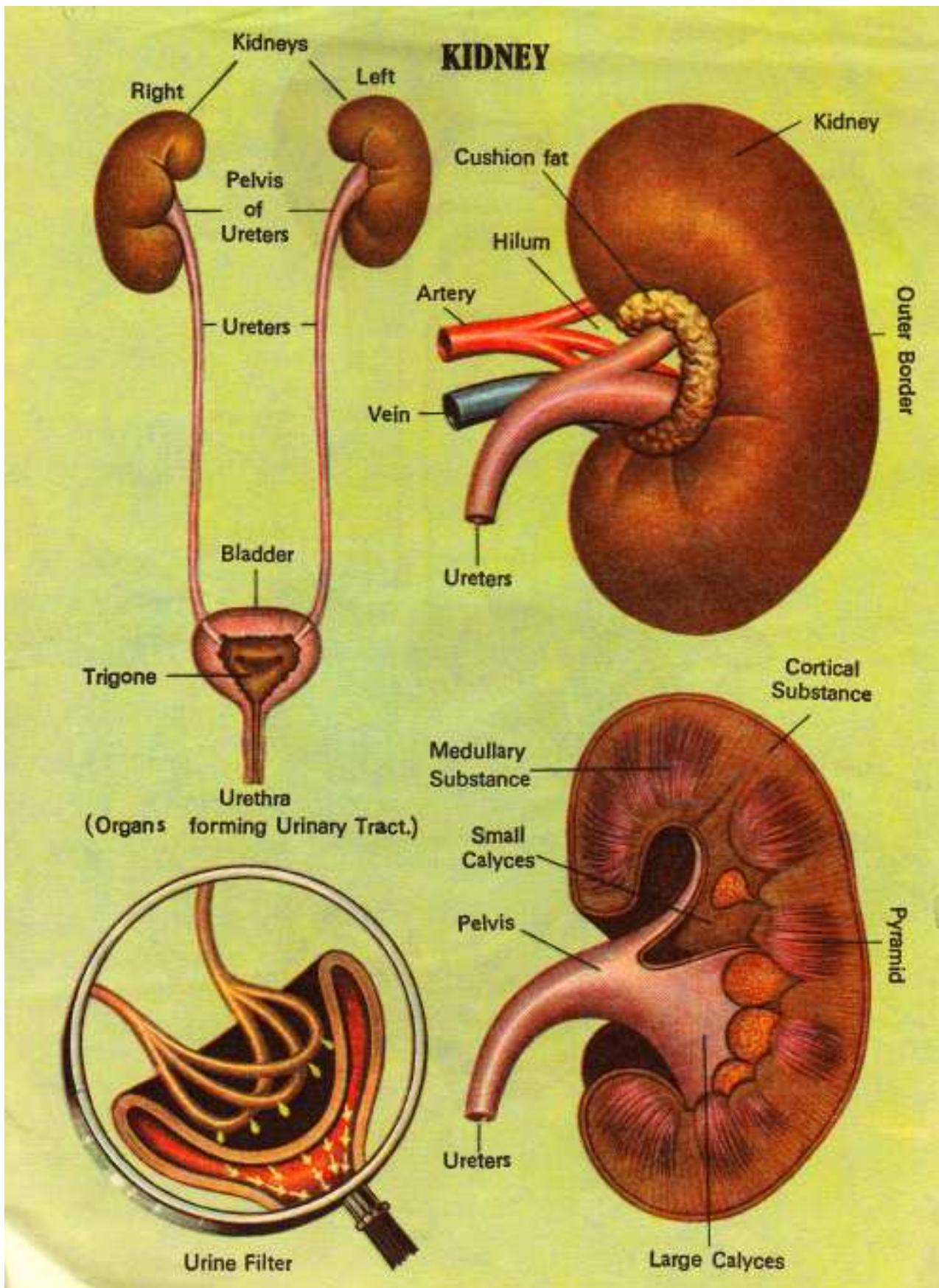

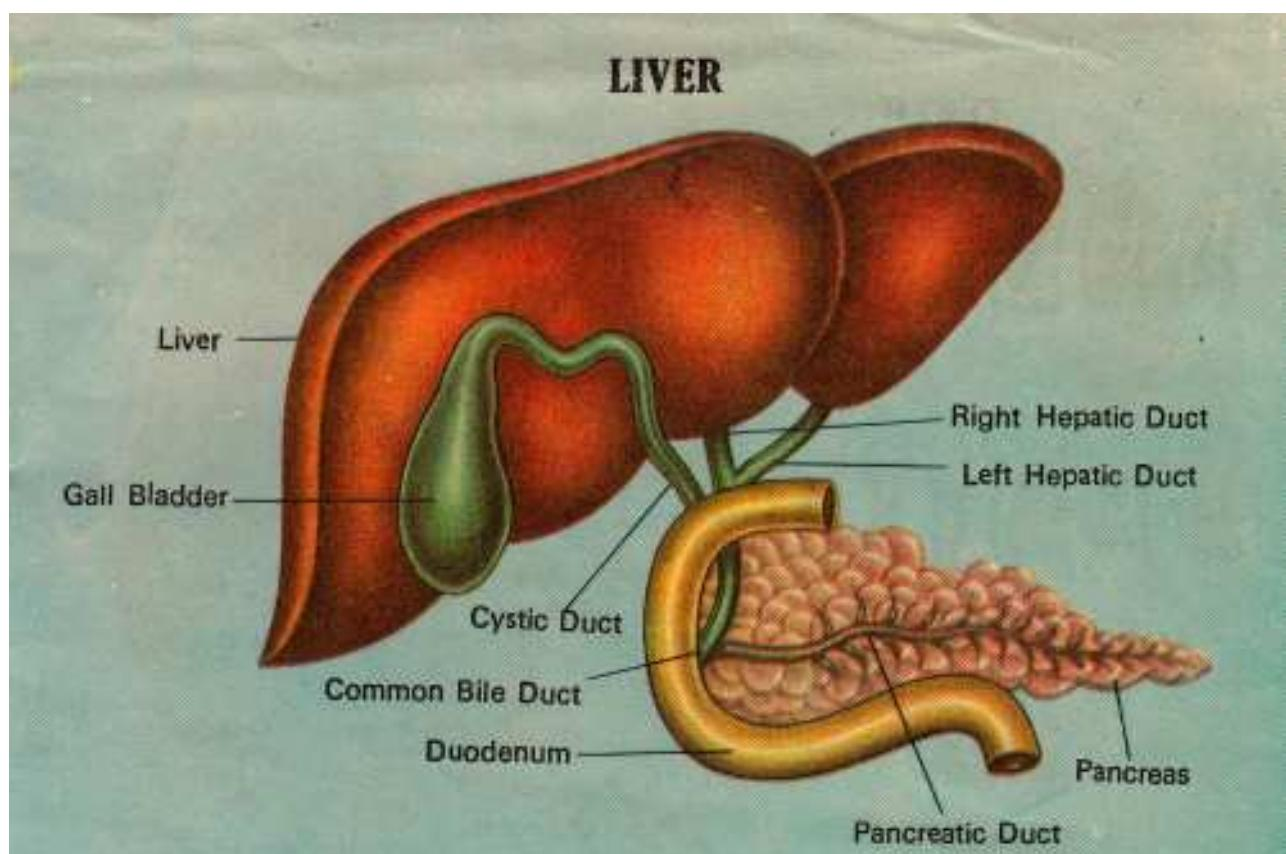

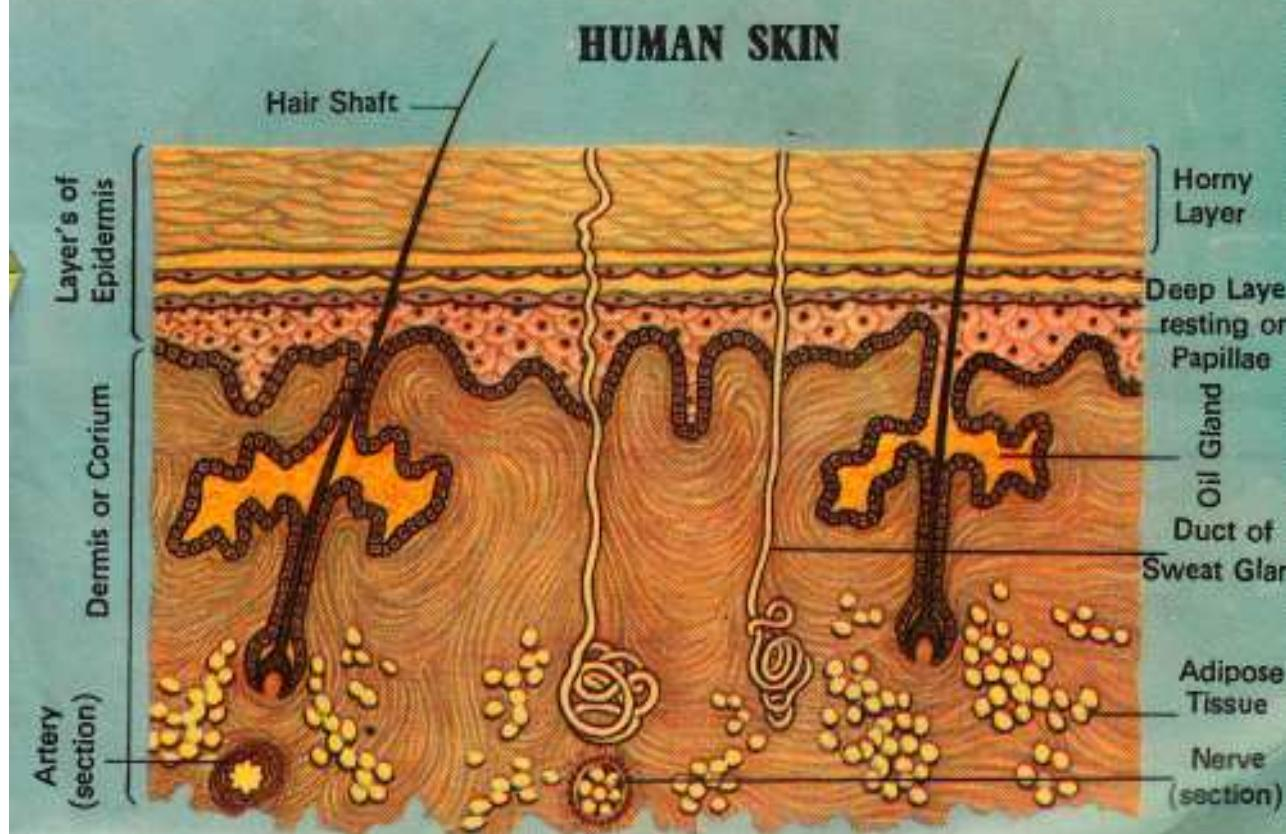

TEETH

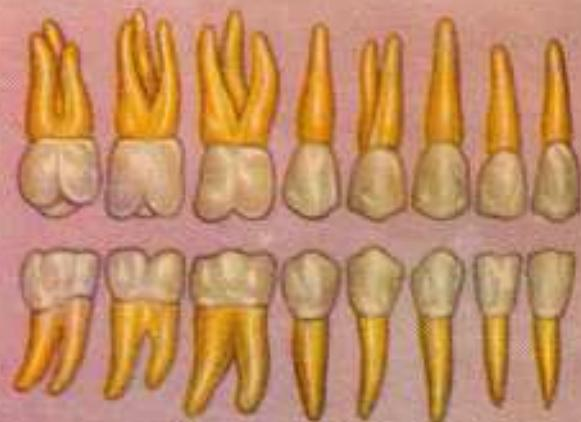

Permanent Teeth
(Rightside of the Jaw)

Part of Maxilla

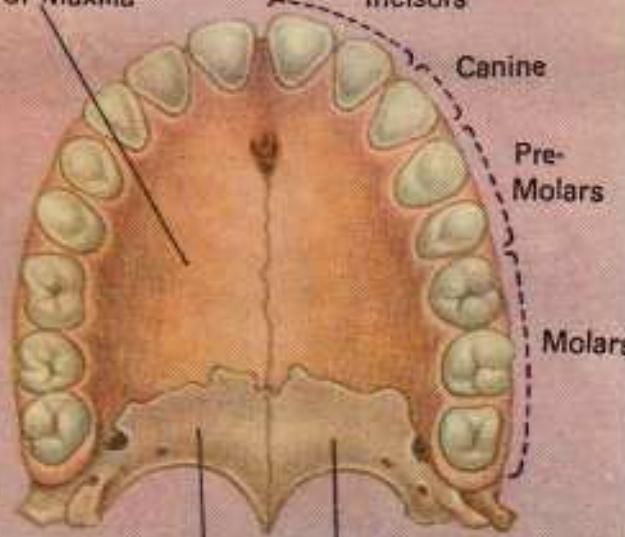

Part of Palatine Bones



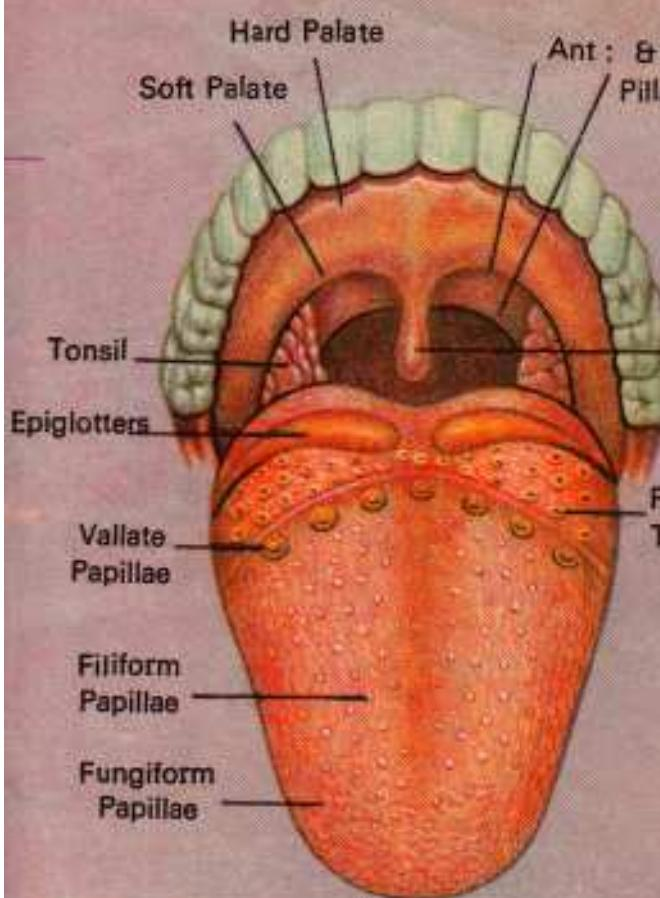

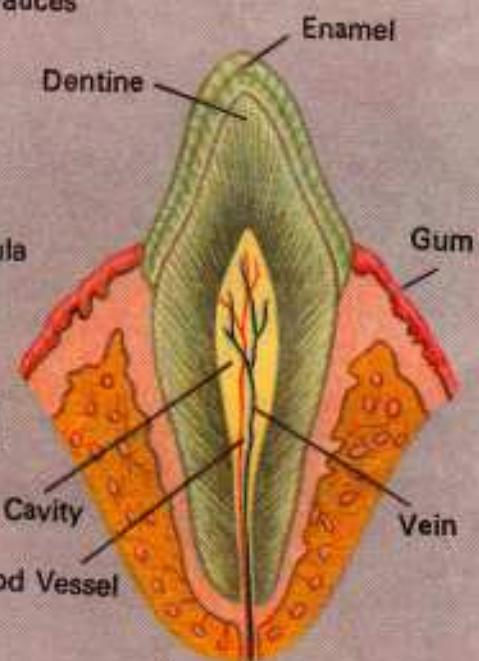

Cross Section of a Tooth

TONGUE



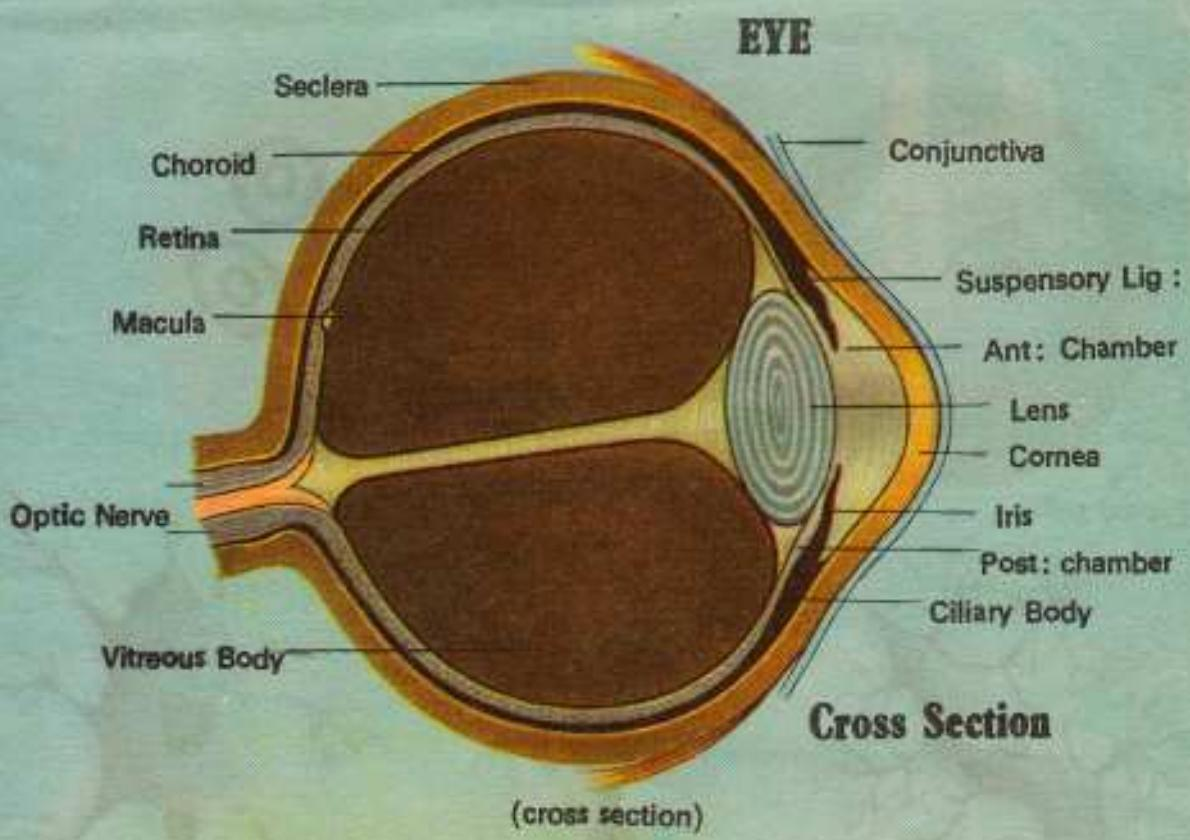

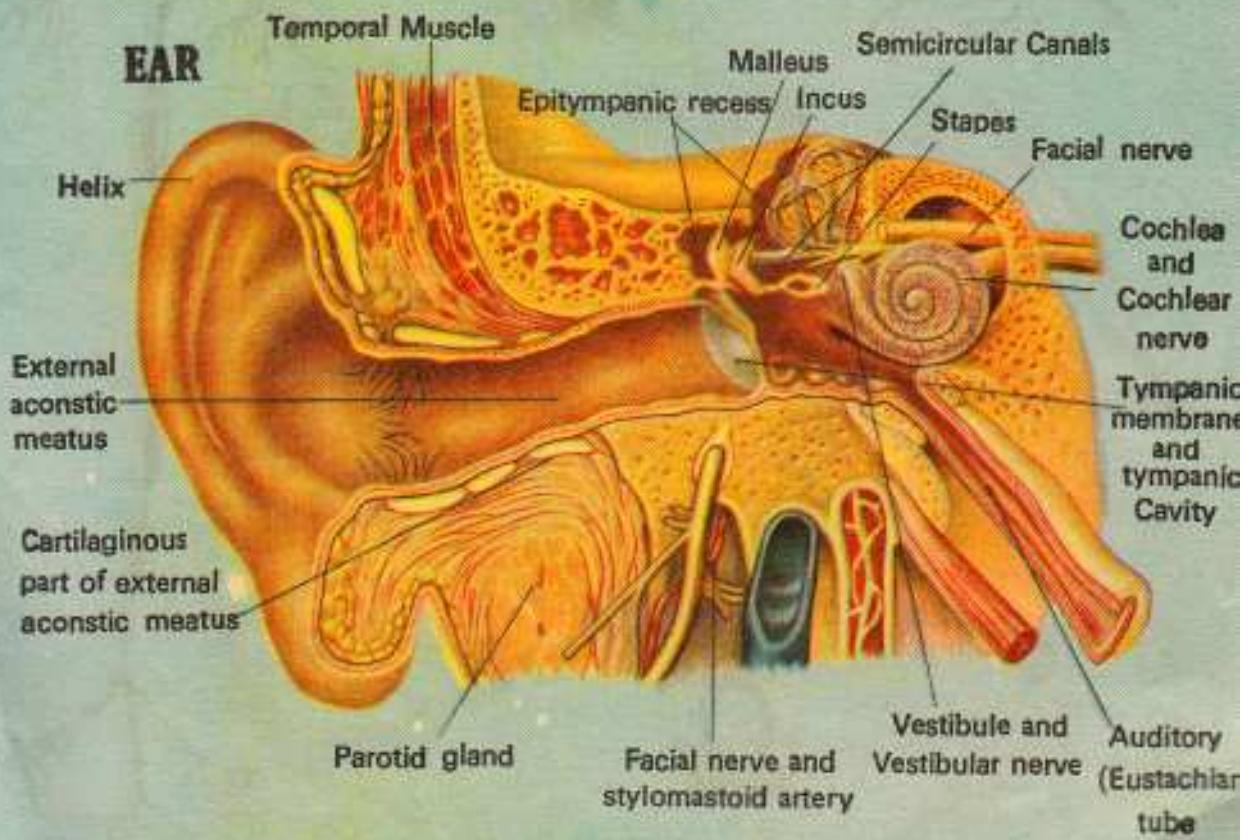

CELLS



Typical cell.

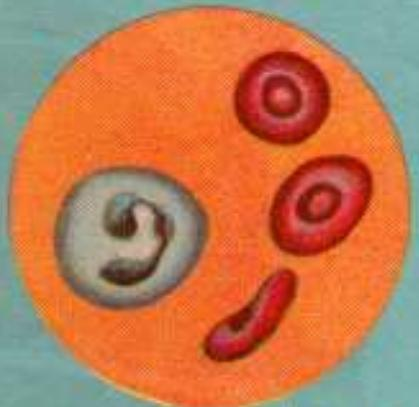

Blood cells



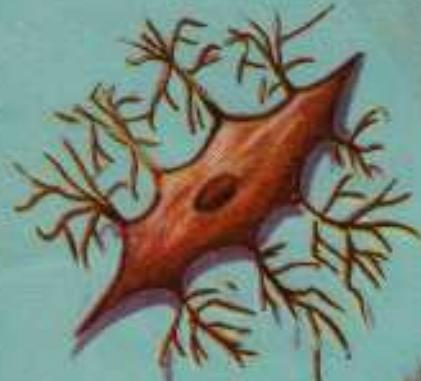

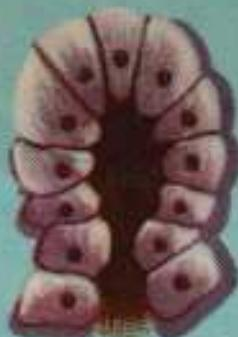

Muscle cells





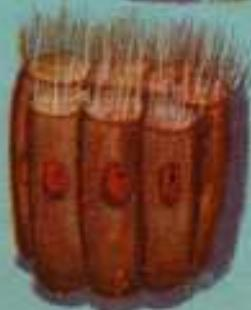

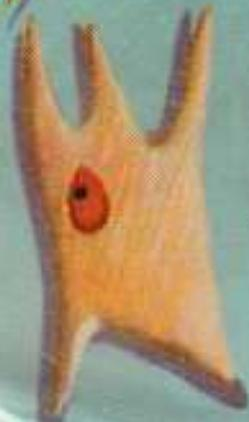

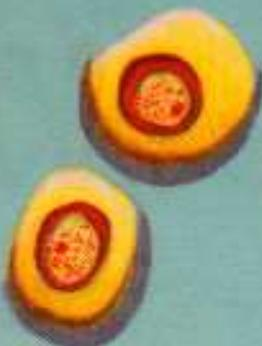

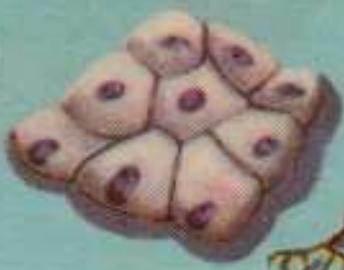

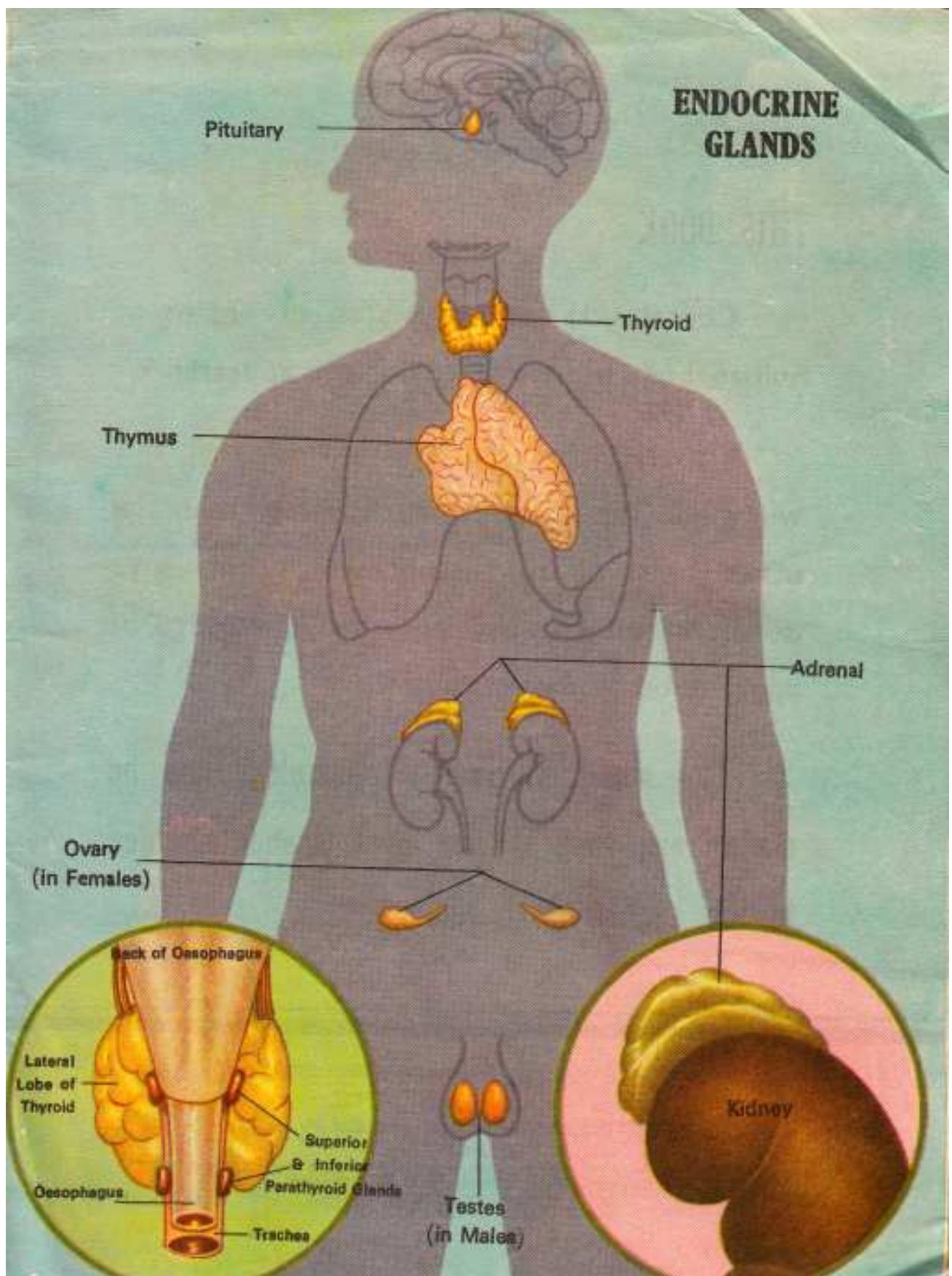

THIS BOOK

Contains 15 colour plates of organs of human body in natural colour and appearance.

This is introduced with an idea that this will guide the students much better than the other texts of this nature which only give details of subject but not the knowledge of appearance of the organs.

The study of Human physiology can be made very easy if this book is supplemented to the regular text books.

Phone: 523635. 773927.

INDIAN BOOK DEPOT

2937-Bahadur Garh Road, Near Deputy Ganj,
DELHI-110 006.

Publishers: Annai Nilayam, P.B.211, Sivakasi, India.